

00272744 - 1000

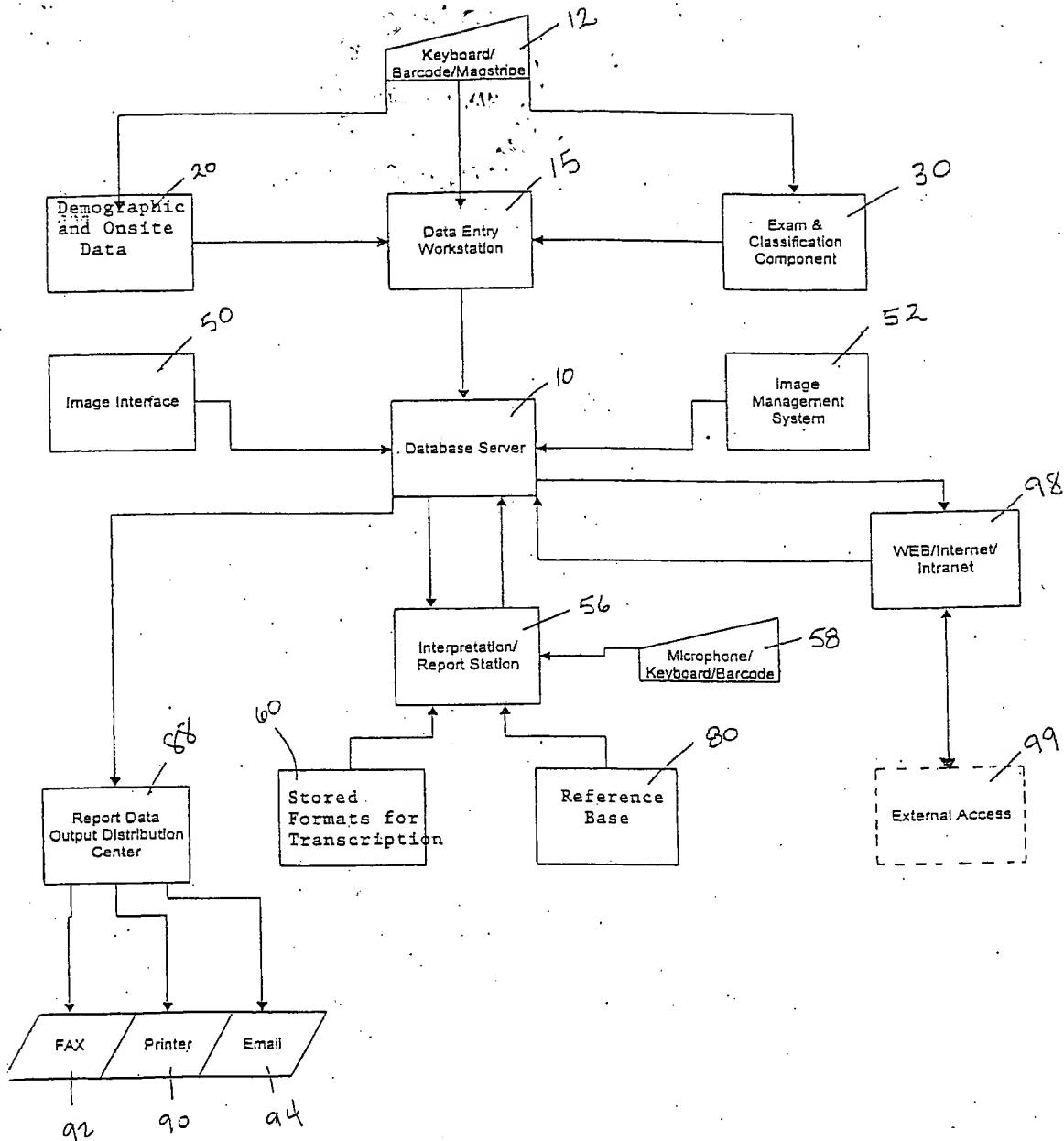

Figure 1

RAMS - Lapointe, Mark

Patient	Detail
Lapointe, Jeanine	
Lackos, Donna	
Lackos, Donna	
Lackos, Donna	
Laddson, David	
Laddson, Jennifer	
Laique, Nicole	
Laique, Margaret	
Lambert, Chelsea	
Lambert, Frances	
Lancaster, Betty	
Landl, Annie	
Landers, Paul	
Landin, Julie	
Lané, Gwendolyn	
Lane, Audrey	
Lapford, John	
Langley, Emma	
Langley, Martha	
Lapointe, Mark	
Lany, Pearson	
Lasillier, Sarah	

Select the personnel type. Type last name below.

14

Title: Mr.

First Name: Mark

Last Name: Lapointe

Middle Name: W

SSN: 123-45-6789

DOB: 05/06/1972

MRN: 4835512

Gender: Male Female

Notes:

Office: 10600 Location: 10600

Figure 2

PACMED - PATIENT REQUEST

Patient		Procedure		Exam Date		Patient Detail		ICD Codes	
<input type="text" value="Lapointe, Mark W."/>	<input type="button" value="Edit"/>	<input type="button" value="Print"/>	<input type="button" value="Close"/>	<input type="button" value="Save"/>	<input type="button" value="Logout"/>	<input type="button" value="Print"/>	<input type="button" value="Edit"/>	<input type="button" value="Print"/>	<input type="button" value="Edit"/>
Select an exam from the list on the left and add the procedures to the examination below.									
<input type="checkbox"/> CT Scan 39 <input type="checkbox"/> Mammogram <input type="checkbox"/> MRI <input type="checkbox"/> Nuclear Med <input type="checkbox"/> Ultrasound <input type="checkbox"/> X-Ray 42 <hr/> <input type="checkbox"/> ABDOMEN FLAT AND UPRIGHT <input type="checkbox"/> abdominal series <input type="checkbox"/> Acroiliacular Joint <input type="checkbox"/> Additional views, mammogram <input type="checkbox"/> Ap Chest <input type="checkbox"/> BA ENEMA <input type="checkbox"/> BE AIR CONTRAST <input type="checkbox"/> Bilateral Ankles <input type="checkbox"/> Bilateral Elbows <input type="checkbox"/> Bilateral Feet <input type="checkbox"/> Bilateral Femurs <input type="checkbox"/> Bilateral Hands <input type="checkbox"/> Bilateral Heels <hr/> <input type="checkbox"/> Stomach Pain <input type="checkbox"/> 46									
Request No:	5551212		Req By:	ml		Req. Unit:	Outpatient		
Referring:			Referred by:	Pressly, Jennings Dr		Exam Date:	10/6/00		
Read Date:	10/6/00		Clinical Notes:			ICD Codes:	995.5, V1		
Status:	Pending		Date Requested:	9/26/00 10:41:13 AM		Status Modified:	9/26/00 10:59:49 AM		
Procedure:	abdominal series		Comments:			Comments:			
Entered:	Mark Lapointe		Entered:	Mark Lapointe		Entered:	Mark Lapointe		
Entered:			Entered:			Entered:			

Figure 3

卷之三

Figure 4

Figure 5

RAMS - Lapointe, Mark W - 5551212; 07/06/2000 00:00:00			
<input checked="" type="checkbox"/> UnRead <input type="checkbox"/> Read <input type="checkbox"/> Draft <input type="checkbox"/> Hold		<input type="checkbox"/> Pending <input type="checkbox"/> Approved <input type="checkbox"/> Rejected <input type="checkbox"/> Escalated	
<input type="checkbox"/> Requested <input type="checkbox"/> Received <input type="checkbox"/> Deleted <input type="checkbox"/> Sent		<input type="checkbox"/> Processed <input type="checkbox"/> Edited <input type="checkbox"/> Deleted <input type="checkbox"/> Sent	
<input type="checkbox"/> abdominal series <input type="checkbox"/> Pending		<input type="checkbox"/> 9/26/00 10:41:13 AM <input type="checkbox"/> 9/26/00 10:53:49 AM	
<p style="text-align: center;">One Touch Reporting</p> <p style="text-align: center;">Send</p> <p style="text-align: center;">Print</p> <p style="text-align: center;">Email</p> <p style="text-align: center;">Fax</p> <p style="text-align: center;">Report</p> <p style="text-align: center;">Cancel</p> <p style="text-align: center;">Logout</p>			
<p>ABDOMINAL SERIES: Abdominal series examination demonstrates clear lung fields. The bowel gas pattern is unremarkable with normal definition of the psoas margins. Flank stripes appear well defined. Bony structures are intact as visualized. No evidence of free air accumulation or abnormal bowel gas collection is detected.</p> <p style="text-align: right;">✓ 68</p> <p>Impression: Abdominal series within normal limits.</p>			
<p>Afroid, Darrell Barnett, Elina Blackwell, Elisa Carroll, Fay Dear, Donna Edwards, Shareon Gingras, Richard Kelly, Marita ✓ 34 Lapointe, Mark W Pearson, Larry 5551212; 07/06/2000 00:00:00 </p>			

Figure 6

RAMS - Edit Tree					
<input type="checkbox"/> Head CT	<input type="checkbox"/> Brain MRI	<input type="checkbox"/> Eye MRI	<input type="checkbox"/> Bone Scan	<input type="checkbox"/> Chest X-ray	<input type="checkbox"/> ECG
<input type="checkbox"/> Abdomen	<input checked="" type="checkbox"/> Normal Abdominal series	<input type="checkbox"/> Small bowel obstruction	<input type="checkbox"/> Partial small bowel obstruction	<input type="checkbox"/> Ileus	<input type="checkbox"/> Probable ileus
<input type="checkbox"/> Extremity	<input type="checkbox"/> Gastrointestinal	<input type="checkbox"/> Genitourinary	<input type="checkbox"/> Head and Neck	<input type="checkbox"/> Intraoperative and Vascular	<input type="checkbox"/> Lower Extremity
<input type="checkbox"/> Nuclear Medicine	<input type="checkbox"/> Spine	<input type="checkbox"/> Spine CT	<input type="checkbox"/> Ultrasound	<input type="checkbox"/> Upper Extremity	<input type="checkbox"/> Operative Fluoroscopy
<input type="checkbox"/> Mammograms	<input type="checkbox"/> Procedures \ Notes				
<p style="text-align: center;">Editing Normal Abdominal series</p> <p style="text-align: right;">Add New</p> <p>Detail</p> <p>ABDOMINAL SERIES Abdominal series examination demonstrates clear lung fields. The bowel gas pattern is unremarkable with normal definition of the psoas margins. Flank stripes appear well defined. Bony structures are intact as visualized. No evidence of free air accumulation or abnormal bowel gas collection is detected.</p> <p>Impression: Abdominal series within normal limits.</p>					
<p style="text-align: right;">Normal Abdominal series</p> <p style="text-align: right;">84</p>					

Figure 7

Figure 8

